

Volume: 25 ml)

Sheep Anti-Rat Glomeruli (GBM) Serum (PTX-001S)

For the Induction of Passive Anti-GBM Nephritis

Materials supplied:

Anti-GBM Serum, 25 ml, in 0.02 M phosphate buffered saline PBS, pH 7.3. Store at –20 C or below. Avoid repeated freezethaw. *Slight precipitate may form when thawed, centrifuge x 3,000-5,000 RPM*, 30 minutes before injection. This product has not been validated in mice.

Directions for use:

Each bottle contains sufficient antibody to induce passive anti-GBM nephritis in at least 25 rats* (175-200 gm) when used according to the instructions below. Please read carefully before starting the procedure.

Injection of anti-GBM Serum: Anesthetize rats and inject anti-GBM serum into a tail vein over a 15 second period. Production of disease is dose dependent, it is important that the complete dose of antibody is delivered (recommended dose of 0.4- 0.5 ml/ 100 gm body weight). Due to variability in antisera lots, source of rats, and investigator preferences, we recommend that dose-response studies be performed to establish the desired severity of disease from each lot of antisera.

Description of Renal Disease:

Heterologous disease: Linear deposits of heterologous sheep IgG are noticeable in glomerular basement membrane by immunofluorescence within minutes increasing in intensity by 3-5 days after injection of a single bolus of anti-GBM. Rat C_3 also localizes in a linear pattern and proteinuria develops after 24 hours.

Autologous disease becomes noticeable after 8-10 days following administration of anti-GBM antibody evidenced by increased proteinuria and glomerular localization of rat **Probetex**, Inc.

(autologous) IgG in a linear pattern by immunohistochemistry (Figure 1). By 3 weeks, proteinuria can be expected to reach over 200 mg/24 hours and glomerular lesions (Figure 2) are apparent, increasing in severity over time leading to glomerulosclerosis[#].

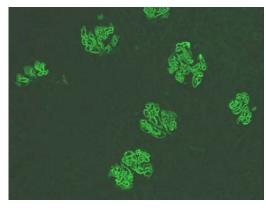

Figure 1. Immunofluorescence localization of immune deposits (rat IgG) in a linear pattern in the glomerular capillary wall 3 weeks after initiation of anti-GBM nephritis.

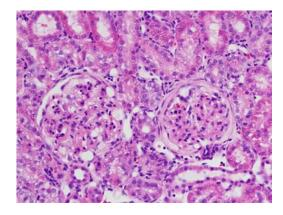

Figure 2. Glomerular crescents, mesangial hypercellularity and capillary distortion 3 weeks after initiation of anti-GBM disease.

- 1. Salant DJ, Cybulsky AV: Experimental glomerulonephritis. Meth. Enzymol 62:421-461, 1988.
- * Sprague-Dawley strain recommended. Other strains not tested.
- # Chronic disease not verified using Probetex anti-GBM antibody.

(210) 616-9515 FAX: (210) 616-9914 e-mail: info@probetex.com